

A 2 cm lesion MW ablation treatment

Physician: Dr. Pablo Navarro Vergara

Location: Hospital Universitario de Puerto Real - Cádiz, Spain



CLINICAL CASE

Woman 76 years old with cirrhosis and HCV. Presents an hepatic LOE in segment VII of 2 cm of diameter in which is performed ablation with TATO ablation device.



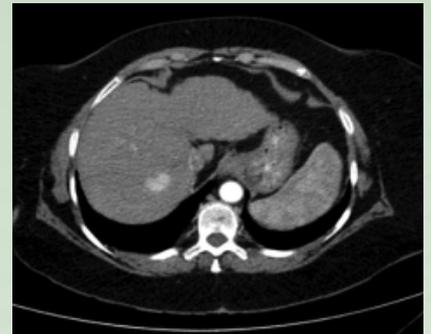

Pre-Ablation CT Image

PROCEDURE

15 min ablation, with 25 W of Power with one 14G, 15 cm antenna.



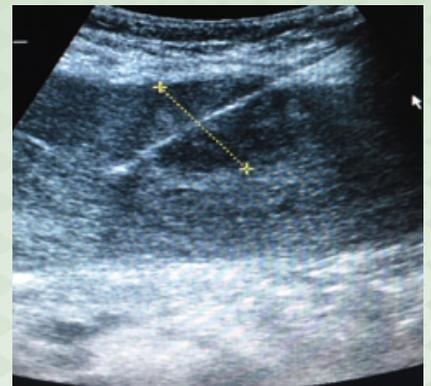

Pre-Ablation US Image

FOLLOW UP/ CONCLUSION

In follow-up CT, after four weeks of the intervention, it is observed complete ablation of the lesion with good clinical evolution.



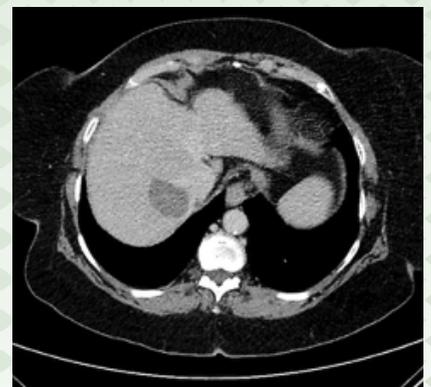

4 Weeks Follow up CT-scan

PRODUCTS USED

1 unit of TATOpro 14G, 15 cm.

TATO and TATOpro are a trademark of Biomedical srl.
TATO and TATOpro are manufactured by Biomedical and exclusively distributed by Terumo Europe NV in EMEA region.
Please contact your Terumo local sales representative for more information.

<https://www.terumo-europe.com/en-emea/Treat-liver-cancer-with-Terumo-2018>

byagency

PUSHING BOUNDARIES

TERUMO
INTERVENTIONAL
SYSTEMS